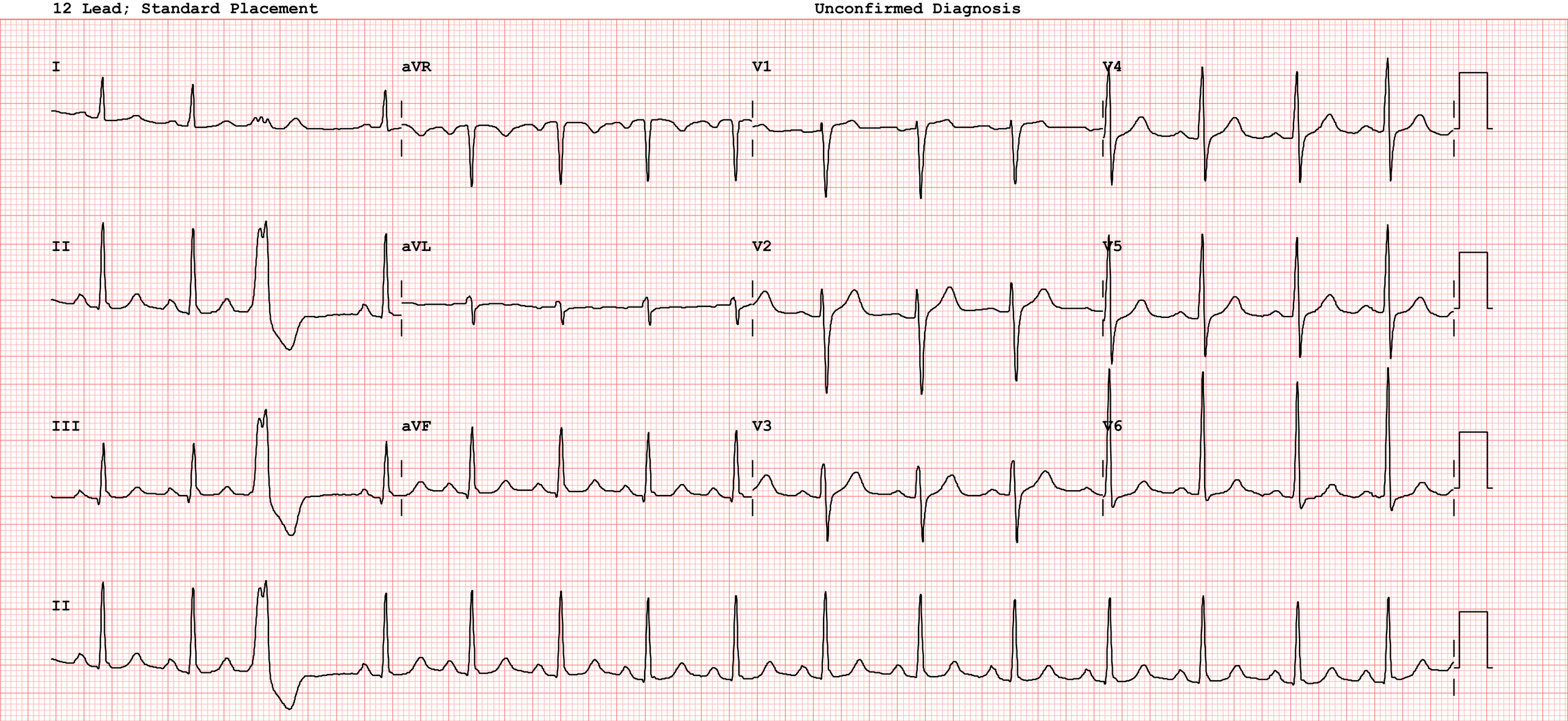
AFSAR 27/08/2020 18:33:55

43 Years Female SRINIVASA HEART CENTRE,HNK,WGL.

Rate	92	. SINUS RHYTHM	.....normal P axis, V-rate 50- 99
RR	652	. VENTRICULAR PREMATURE COMPLEX	.....V complex w/ short R-R interval
PR	181	. CONSIDER LEFT ATRIAL ENLARGEMENT	.....wide or notched P waves
QRSD	100	. PROBABLE LEFT VENTRICULAR HYPERTROPHY	.....multiple LVH criteria
QT	362		
QTcB	448		
QTcF	417		
--AXIS--			
P	70		
QRS	65		
T	61		

- ABNORMAL ECG -

12 Lead; Standard Placement Unconfirmed Diagnosis



Device: Speed: 25 mm/sec Limb: 10 mm/mV Chest: 10.0 mm/mV F 60~ 0.15-150 Hz 100B CL P?